

Images in clinical medicine (9)



Aortic knuckle calcification

Surya Besant Natarajan, Krishna Prasanth Baalann

Corresponding author: Surya Besant Natarajan, Department of Community Medicine, Sree Balaji Medical College and Hospital, Bharath Institute of Higher Education and Research, Shankar Nagar, Chromepet, Chennai, Tamil Nadu 600044, India. suryauk4@gmail.com

Received: 11 Oct 2021 - Accepted: 07 Apr 2023 - Published: 12 Apr 2023

Keywords: Hypertension, rheumatic fever, dyspnea

Copyright: Surya Besant Natarajan et al. Pan African Medical Journal (ISSN: 1937-8688). This is an Open Access article distributed under the terms of the Creative Commons Attribution International 4.0 License (https://creativecommons.org/licenses/by/4.0/), which permits unrestricted use, distribution, and reproduction in any medium, provided the original work is properly cited.

Cite this article: Surya Besant Natarajan et al. Aortic knuckle calcification. Pan African Medical Journal. 2023;44(168). 10.11604/pamj.2023.44.168.31991

Available online at: https://www.panafrican-med-journal.com//content/article/44/168/full

Aortic knuckle calcification

Surya Besant Natarajan^{1,8}, Krishna Prasanth Baalann¹

¹Department of Community Medicine, Sree Balaji Medical College and Hospital, Bharath Institute of Higher Education and Research, Shankar Nagar, Chromepet, Chennai, Tamil Nadu 600044, India

*Corresponding author

Surya Besant Natarajan, Department of Community Medicine, Sree Balaji Medical College and Hospital, Bharath Institute of Higher Education and Research, Shankar Nagar, Chromepet, Chennai, Tamil Nadu 600044, India

Image in medicine

Aortic knuckle calcification is a condition where there is deposit of calcium in aortic valve causing reduced blood flow through the same. The condition usually presents in old age as a complication of rheumatic heart disease or Infective Endocarditis. Risk factors include old age, raised blood pressure and coronary heart disease. A 60-year-old female came with chief complaints of breathing difficulty for one month (grade 2 dyspnea) along with chest pain for two days. There was a history of rheumatic fever five years ago and was treated with a ten days course of penicillin. On examination, her blood pressure was found to be 150/100mmHg. Chest X-ray was taken and it





showed aortic knuckle calcification. The patient was started on anti-hypertensive drugs and

rheumatic fever prophylaxis and was planned for surgical valve replacement after 3 months.

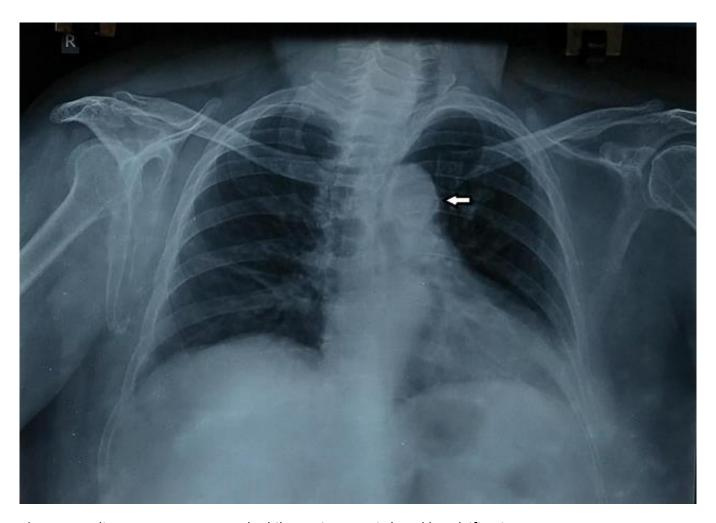

Figure 1: radio-opaque mass over the hilar region: aortic knuckle calcification