

Images in clinical medicine



Pituitary stalk interruption syndrome

Krittin Ousirimaneechai, @Thiti Snabboon

Corresponding author: Thiti Snabboon, Excellence Center in Diabetes, Hormone, and Metabolism, King Chulalongkorn

Memorial Hospital, Thai Red Cross Society, Bangkok, Thailand. snabboon@yahoo.com

Received: 31 Mar 2022 - Accepted: 13 Apr 2022 - Published: 23 Mar 2023

Keywords: Hypopituitarism, posterior pituitary ectopia, stalk interruption

Copyright: Krittin Ousirimaneechai et al. Pan African Medical Journal (ISSN: 1937-8688). This is an Open Access article distributed under the terms of the Creative Commons Attribution International 4.0 License (https://creativecommons.org/licenses/by/4.0/), which permits unrestricted use, distribution, and reproduction in any medium, provided the original work is properly cited.

Cite this article: Krittin Ousirimaneechai et al. Pituitary stalk interruption syndrome. Pan African Medical Journal. 2023;44(144). 10.11604/pamj.2023.44.144.34585

Available online at: https://www.panafrican-med-journal.com//content/article/44/144/full

Pituitary stalk interruption syndrome

Krittin Ousirimaneechai^{1,2}, Thiti Snabboon^{1,2,&}

¹Department of Medicine, Faculty of Medicine, Chulalongkorn University, Bangkok, Thailand, ²Excellence Center in Diabetes, Hormone and Metabolism, King Chulalongkorn Memorial Hospital, Thai Red Cross Society, Bangkok, Thailand

Corresponding author

Thiti Snabboon, Excellence Center in Diabetes, Hormone, and Metabolism, King Chulalongkorn Memorial Hospital, Thai Red Cross Society, Bangkok, Thailand

Image in medicine

A 22-year-old man presented with short stature and delayed puberty. He was born a healthy newborn and has achieved normal developmental milestones. The patient sometimes complained of lethargy and cold intolerance, which responded well to symptomatic treatment. His height at presentation was 145 cm (below the 3rd percentile) with a BMI of 18.5 kg/m². His external genitalia was a Tanner stage II with small testes bilaterally. The hormonal test showed anterior pituitary hormone deficiencies and his karyotype was 46, XY. MRI study revealed typical pituitary stalk interruption syndrome (PSIS) features. His height and sexual development responded well to hormonal replacement. PSIS is a rare congenital

Article 3



disorder of hypopituitarism with an incidence of 0.5/100,000 live births. Its etiology is still elusive with less than 10% of genetic predisposition. Classical triad MRI findings are characterized by markedly thin or absent pituitary stalk, ectopic posterior pituitary or bright spot position, and hypoplasia or aplasia of the anterior pituitary lobe within a small sellar fossa. The ectopic bright spot may be found anywhere along the infundibular axis, with commonly reported at the level of an infundibular recess of the third ventricle. Clinical

presentation is heterogeneous depending on either isolated or multiple anterior pituitary hormone deficiencies, extra-pituitary malformations especially midline structure defects, and the age of diagnosis. Growth hormone deficiency and hypogonadism are the most common presentation, whereas posterior pituitary function is intact. Early recognition and timely hormonal replacement are pivotal roles in improving clinical outcomes.

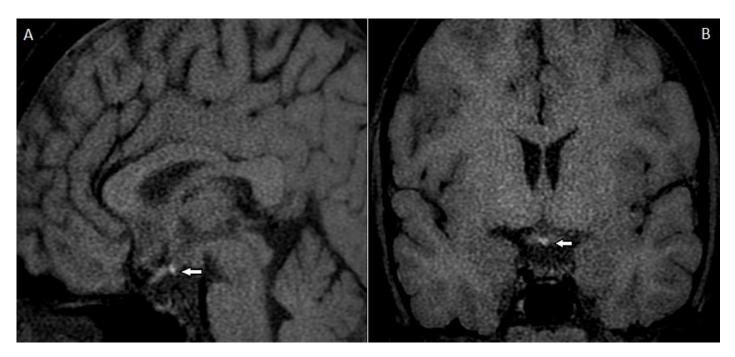

Figure 1: MRI pituitary gland, T1-weight non-contrast sagittal: A) and coronal view; B) showing a shallow sella turcica with the hypoplastic pituitary gland, interrupted pituitary stalk, and an ectopic bright spot site at the infundibular recess (arrow)