

Case report

Maxillofacial metastasis from breast cancer

Tariq Namad^{1,&}, Zineb Benbrahim¹, Rajae Najib¹, Afif Mohammed², Soufiane Baggar¹, Nezar Bouyahia¹, Samia Arifi¹, Nawfel Mellas¹

¹Department of Medical Oncology, Hassan II University Hospital, Fez, Morocco, ²Department of Radiation Therapy, National Institut of Oncology, Rabat, Morocco

[&]Corresponding author: Tariq Namad, Department of Medical Oncology, Hassan II University Hospital, Fez, Morocco

Key words: Breast cancer, maxillofacial, metastasis

Received: 03/07/2014 - Accepted: 26/08/2014 - Published: 15/10/2014

Abstract

Metastatic tumors to paranasal sinuses are exclusively rare. In this paper, we report a case of breast carcinoma metastasizing to the right maxilla. The metastasis occurred 5 years after radical mastectomy and presented as a primary sinonasal mass. The diagnosis was confirmed with histopathologic and immunohistochemical examination however the patient died before starting any specific treatment because of tumor bleeding.

Pan African Medical Journal. 2014; 19:156 doi:10.11604/pamj.2014.19.156.4948

This article is available online at: <http://www.panafrican-med-journal.com/content/article/19/156/full/>

© Tariq Namad et al. The Pan African Medical Journal - ISSN 1937-8688. This is an Open Access article distributed under the terms of the Creative Commons Attribution License (<http://creativecommons.org/licenses/by/2.0>), which permits unrestricted use, distribution, and reproduction in any medium, provided the original work is properly cited.

Introduction

Metastatic tumors in the maxillary sinus are uncommon. The first cases reported in the literature were described by Bernstein et al. in 1966. Since then few cases have been published. In this paper, we are describing a case of metastatic breast cancer in the right maxillary sinus and we review different data about diagnosis and treatment of this entity.

Patient and observation

In June 2007, a 72-year-old female with history of diabetes was diagnosed as having a grade 2, hormone receptors positive, HER2 negative infiltrating ductal cancer of the left breast. Left radical mastectomy with axillary regional lymph node dissection was performed. Three lymph nodes were involved among twelve analyzed. The patient underwent adjuvant chemotherapy, radiotherapy and tamoxifen based endocrinotherapy for 5 years. In February 2013, the patient experienced a right-sided headache without nasal obstruction and epistaxis. One month later, a right facial mass, causing decreased visual acuity, ptosis and collateral venous circulation in the periorbital region were clinically noted (**Figure 1**). The Rhinoscopy revealed normal respiratory mucosa. The craniofacial CT objectified a solid mass occupying the right maxillary with orbital and endonasal extension (**Figure 2**). The sinonasal biopsies confirmed the diagnosis of metastasis from breast cancer with positivity of hormone receptors. The complementary work up revealed pulmonary metastases. No other distant metastases were revealed on abdomen and pelvis CT scan. The patient was referred to the Department of medical oncology of Hassan II University Hospital for palliative chemotherapy, however the patient died of tumor hemorrhage before starting specific treatment.

Discussion

Metastatic tumors involving the head and neck region are very uncommon, nevertheless, metastatic diseases occurring in the nose and paranasal sinuses are exclusively rare [1-3] and not exceeding 1% of all malignant tumors produce metastatic foci in the jaws [4]. The most known tumors to have a potential to give metastases in this area are renal cancer [5], followed by testicular tumors, bronchial cancer, gastrointestinal neoplasm and breast cancer [3]. The metastatic breast cancer can also give metastases in other sites of the facial maxillary area such as the sphenoidal sinus [6], frontal sinus [7,8] and ethmoidal [9,10], even more in the vascular channels [9]. The distant spread is unusual before the disease spreads locally, and distant metastases are uncommon in the absence of lymph node metastases [11]. Whilst, some authors [12] showed the role of the vertebral venous plexus in tumor spread. Other authors showed that ethmoidal involvement by metastatic carcinoma might be due to direct transcribrosal [3,13]. The metastatic tumors to the paranasal sinuses have no distinctive clinical features, it may be asymptomatic or may be presented as facial pain, epistaxis, nasal obstruction and facial asymmetry as the main manifestations [5,13] and they can mimic a primary facial cancer. Nevertheless, diplopia, epiphora, blepharoptosis, decreased visual acuity and proptosis are the main clinical symptoms when the metastatic tumor develops in the orbit [14-16]. Surgical excision is still the preferred treatment, unfortunately this therapeutic approach cannot be radical, surgery usually being limited to

obtaining a tumor biopsy for differential diagnosis [3] and curative methods to treat such tumors have not met much success [16].

The objective of treatment of these patients is to improve or maintain their quality of life. However, the only palliation is possible since there is either local spread or distant metastasis to other organs [11]. Preventing probable bleeding and pain relief should also be a part of the main goal of treatment [16]. Local radiotherapy is almost always the treatment of choice for pain relief, preventing tumor growth and improving function of the organ [11,17,18]. The prognosis for patients with metastasis to paranasal sinuses is generally poor [18]. In fact, a review of the literature showed that all those patients presenting this finding died some months after diagnosis [3]. In our case the patient died after 2 months after metastasis diagnosis.

Conclusion

In summary, we experienced a case of breast cancer metastasizing in right maxillary sinus 5 years after initial treatment. This case showed a poor prognosis of this localization with death of the patient because of tumor hemorrhage.

Competing interests

The authors declare no competing interests.

Authors' contributions

The work presented here was carried out in collaboration between all authors. TN, ZB and RN analyzed the data and wrote the manuscript. SB, NB and AM have been involved in the acquisition of clinical data. SA and NM participated in reviewing the scientific literature and contributed to the final version of the manuscript. All authors read and approved the final manuscript.

Figures

Figure 1: clinical presentation of the maxillary metastasis from breast cancer (right facial mass, ptosis and collateral venous circulation)

Figure 2: radiological presentation of the maxillary metastasis from breast cancer (solid mass occupying the right maxillary with orbital and endonasal extension)

References

1. Friedmann I, Osborne DA. Metastatic tumours of the ear, nose and throat region. *J Laryngol Otol.* 1965 Jul;79:576-91. **PubMed | Google Scholar**
2. Mochimatsu I, Tsukuda M, Furukawa S, Sawaki S. Tumours metastasizing to the head and neck - a report of seven cases. *J Laryngol Otol.* 1993 Dec; 107(12):1171-3. **PubMed | Google Scholar**

3. Marchioni D, Monzani D, Rossi G, Rivasi F, Presutti L. Breast carcinoma metastases in paranasal sinuses, a rare occurrence mimicking a primary nasal malignancy: Case report. *Acta Otorhinolaryngol Ital.* 2004 Apr;24(2): 87-91. **PubMed | Google Scholar**
4. Nishimura Y, Yakata H, Kawasaki T, Nakajima T. Metastatic tumours of the mouth and jaws: a review of the Japanese literature. *J Maxillofac Surg.* 1982 Nov; 10(4): 253-8. **PubMed | Google Scholar**
5. Bernstein JM, Montgomery WW, Balogh K Jr. Metastatic tumors to the maxilla, nose, and paranasal sinuses. *Laryngoscope.* 1966 Apr;76(4):621-50. **PubMed | Google Scholar**
6. Jortay AM. Metastatic tumors in oral cavity pharynx and paranasal sinuses. *Acta Chir Belg.* 1971;70(8):715-28. **PubMed | Google Scholar**
7. Archilei G. Orbito-paranasal metastases of breast carcinoma. *Boll Mal Orecch.* 1959 May-Jun;77(3):218-24. **PubMed | Google Scholar**
8. Myers EN. Metastatic carcinoma of the breast occurring in the frontal sinus. *J Laryngol Otol.* 1968 May;82(5):485-7. **PubMed | Google Scholar**
9. Austin JR, Kershiznek MM, McGill D, Austin SG. Breast carcinoma metastatic to paranasal sinuses. *Head Neck.* 1995 Mar-Apr;17(2):161-5. **PubMed | Google Scholar**
10. Garcia Triguero D, Molina Quiros C, Sanz Fernandez R. Ethmoid metastasis of primary breast tumor. *Acta Otorrinolaringol Esp.* 1998 Mar;49(2):163-4. **PubMed | Google Scholar**
11. Sunitha Carnelio, Gabriel Rodrigues. Maxillary Metastasis of Gastric Adenocarcinoma. *International Journal of Oral-Medical Sciences.* 2004; 3(3): 159-162. **PubMed | Google Scholar**
12. Nahum AM, Bailey BJ. Malignant tumors metastatic to the paranasal sinuses. *Laryngoscope.* 1963 Jul; 73: 942-53. **PubMed | Google Scholar**
13. Monsereez D, Vlaminck S, Kuhweide R, Casselman J. Symmetrical ethmoidal metastases from ductal carcinoma of the breast, suggesting transcribrosal spread. *Acta Otorhinolaryngol Belg.* 2001;55(3):251-7. **PubMed | Google Scholar**
14. Barrs DM, McDonald TJ, Whisnant JP. Metastatic tumors to the sphenoid sinus. *Laryngoscope.* 1979 Aug;89(8):1239-43. **PubMed | Google Scholar**
15. Bloch RS, Gartner S. The incidence of ocular metastatic carcinoma. *Arch Ophthalmol.* 1971 Jun;85(6):673-5. **PubMed | Google Scholar**
16. Stavropoulos MF, Ord RA. Lobular adenocarcinoma of breast metastatic to the mandibular condyle: report of a case and review of the literature. *Oral Surg Oral Med Oral Pathol.* 1993 May;75(5):575-8. **PubMed | Google Scholar**
17. Hirshberg A, Shnaiderman-Shapiro A, Kaplan I, Berger R. Metastatic tumours to the oral cavity-pathogenesis and analysis of 673 cases. *Oral Oncol.* 2008 Aug;44(8):743-52. **PubMed | Google Scholar**
18. Mahmood Reza Ashab Yamin et al. Breast ductal carcinoma metastasis to jaw bones: a case report. *Novel Biomed.* 2014; 2(1): 31-3. **PubMed | Google Scholar**



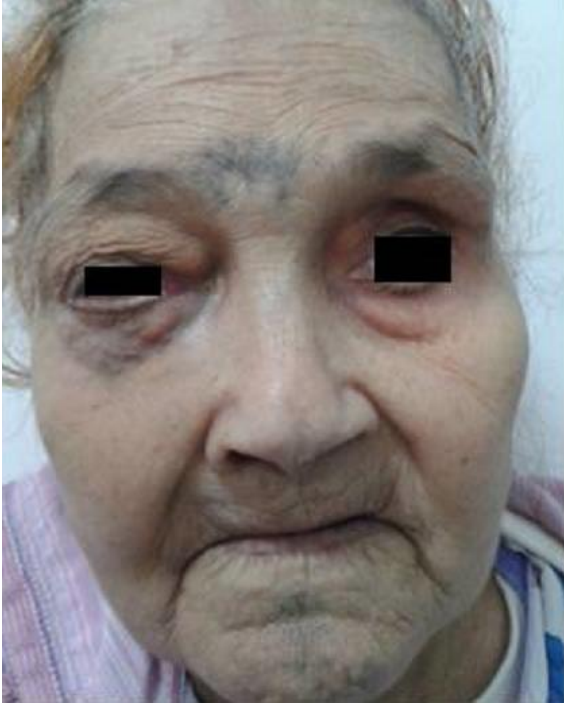

Figure 1: clinical presentation of the maxillary metastasis from breast cancer (right facial mass, ptosis and collateral venous circulation)



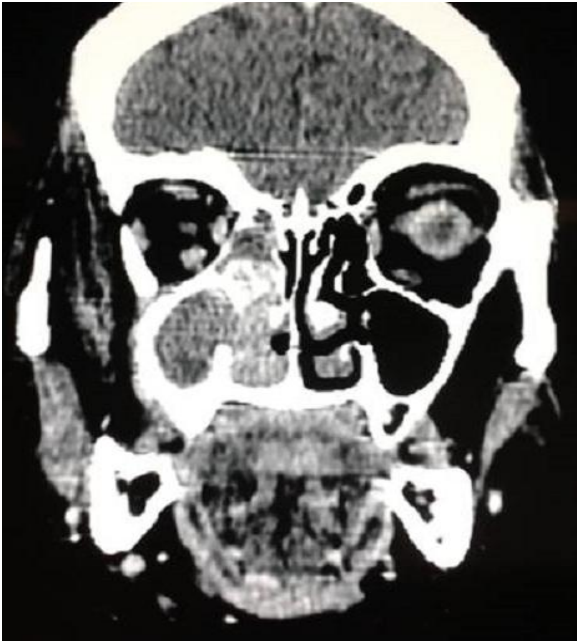

Figure 2: radiological presentation of the maxillary metastasis from breast cancer (solid mass occupying the right maxillary with orbital and endonasal extension)