

Images in clinical medicine



Rosette cataract thirty years after trauma

Amine Zahaf, Nada Bouallegui

Corresponding author: Amine Zahaf, Department of Ophthalmology, Internal Security Forces Hospital, 29 Rue Tahar

Ben Achour, La Marsa, Tunis, Tunisia. amine.zahaf@fmt.utm.tn

Received: 10 Feb 2024 - Accepted: 09 Mar 2024 - Published: 26 Mar 2024

Keywords: Cataract, ocular trauma, ocular injuries

Copyright: Amine Zahaf et al. Pan African Medical Journal (ISSN: 1937-8688). This is an Open Access article distributed under the terms of the Creative Commons Attribution International 4.0 License (https://creativecommons.org/licenses/by/4.0/), which permits unrestricted use, distribution, and reproduction in any medium, provided the original work is properly cited.

Cite this article: Amine Zahaf et al. Rosette cataract thirty years after trauma. Pan African Medical Journal. 2024;47(140). 10.11604/pamj.2024.47.140.42928

Available online at: https://www.panafrican-med-journal.com//content/article/47/140/full

Rosette cataract thirty years after trauma

Amine Zahaf^{1,2,&}, Nada Bouallegui^{1,2}

¹Department of Ophthalmology, Internal Security Forces Hospital, 29 Rue Tahar Ben Achour, La Marsa, Tunis, Tunisia, ²Faculty of Medicine of Tunis, University of Tunis El Manar, 15 Rue Djebel Lakhdhar, Tunis, Tunisia

[®]Corresponding author

Amine Zahaf, Department of Ophthalmology, Internal Security Forces Hospital, 29 Rue Tahar Ben Achour, La Marsa, Tunis, Tunisia

Image in medicine

A 48-year-old healthy woman presented with complaints of diminution of vision in the right eye for the last 8 months. She reported having undergone trauma to her right eye at the age of 18. Visual acuity was 20/40 right eye. The slit lamp biomicroscopy of the right eye showed a central endonucleus cataract with white axial opacities organized in a distinctive Rosette pattern, forming six distinct quadrangular 'petals' (yellow arrow) and a transparent outer epinuclear shell (blue arrow). Notably, the absence of zonular rupture differentiates it from a subluxated cataract. Cataracts with a Rosette or stellate-shaped appearance are typically seen in blunt or ocular injuries. Prior to surgery, patients must be checked

Article 3



for associated lesions, especially zonular dehiscence.

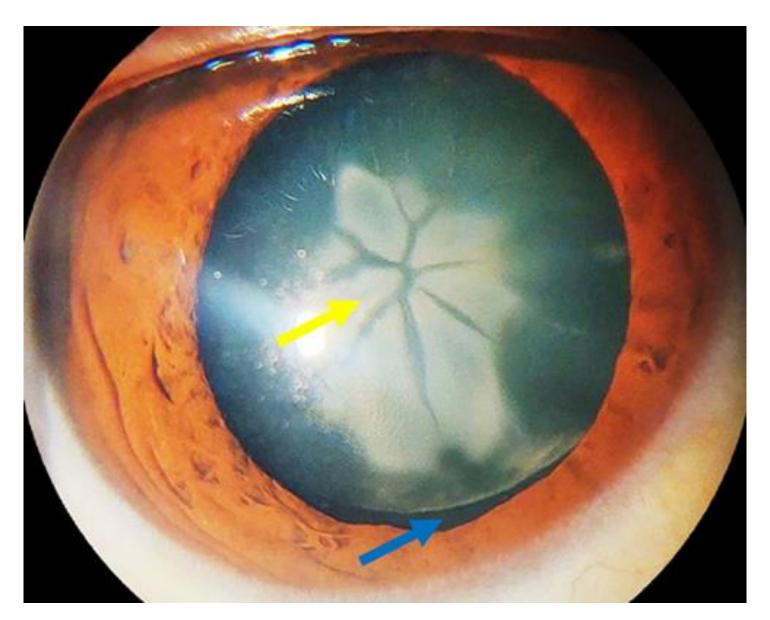

Figure 1: central endonucleus cataract with white axial opacities organized in a distinctive Rosette pattern, forming six distinct quadrangular 'petals' (yellow arrow) and transparent outer epinuclear shells without zonular dehiscence (blue arrow)