

Images in medicine

Intraperitoneal recurrence of renal haemangiopericytoma

Fatima Zahra El M'rabet^{1,&}, Meryem Azegrar¹

¹Department of Medical Oncology, University Hospital Hassan II, Fes, Morocco

[®]Corresponding author: Fatima Zahra El M'rabet, Department of Medical Oncology, University Hospital Hassan II, Fes, Morocco

Key words: Haemangiopericytoma, recurrence, kidney

Received: 20/06/2016 - Accepted: 26/06/2016 - Published: 09/08/2017

Pan African Medical Journal. 2017;27:264. doi:10.11604/pamj.2017.27.264.10106

This article is available online at: http://www.panafrican-med-journal.com/content/article/27/264/full/

© Fatima Zahra El M'rabet et al. The Pan African Medical Journal - ISSN 1937-8688. This is an Open Access article distributed under the terms of the Creative Commons Attribution License (http://creativecommons.org/licenses/by/2.0), which permits unrestricted use, distribution, and reproduction in any medium, provided the original work is properly cited.

Image in medicine

We describe a case of a 53 years old patient who underwent right nephrectomy for a renal tumor in 2005. The histological examination revealed an hemangiopericytoma with graveness signs. Ten years later, the patient developed a huge abdominal mass. CT scan showed a voluminous locally advanced tumor measuring 30*20 cm. The mass was multilobed and hypervascularized (A) Witch was compatible with a hemangiopericytoma. The biopsy confirmed the recurrence of the hemangiopericytoma (B). The patient received a palliative chemotherapy taking into consideration local and metastatic extension. Hemangiopericytoma is a rare vascular tumor that emerges from Zimmerman perocytes. Usually it's a voluminous asymptomatic mass with variable malignancy potential, and no specified clinical or radiological aspects. The standard of care is surgery and it should be suggested even for recurrences, the management of locally advanced and metastatic disease consists on palliative chemotherapy for sarcoma and should be discussed in a pluridisciplinary reunion.





Open Access

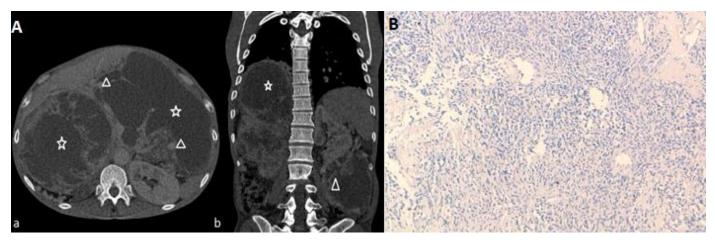

Figure 1: axial (a) and coronal (b) scannographic cuts shouirng an abdominal solidcystic tumor (star) occupying the right nephrectomy space and peritoneum: the mass features a significant angiogenessis in portal phase (A); (B) variable proliferation density of spindle shaped cells disposing in short fascisles within a collagenos matrix; the vascularization is hemangiopericystic (HES X 20)